# A Case of Pulmonary Adenofibroma Treated by Thoracoscopic Resection

Takumi Sonokawa<sup>1</sup>, Yutaka Enomoto<sup>1</sup>, Shinobu Kunugi<sup>2</sup>, Yasuhiro Terasaki<sup>2</sup> and Jitsuo Usuda<sup>1</sup>

<sup>1</sup>Department of Thoracic Surgery, Nippon Medical School Hospital, Tokyo, Japan <sup>2</sup>Department of Analytic Human Pathology, Nippon Medical School, Tokyo, Japan

Pulmonary adenofibroma is a rare biphasic tumor that contains epithelial and stromal components. We report a case of pulmonary adenofibroma in which the tumor was resected by thoracoscopic surgery and the diagnosis was established by histopathology. A 59-year-old woman with a past medical history of pyelonephritis visited our hospital for evaluation of an abnormal opacity on a plain chest x-ray during a comprehensive medical examination. A follow-up chest x-ray showed enlargement of the lesion, and the patient was referred to our department for further management. Chest computed tomography revealed a well-circumscribed nodule measuring 1.4 cm in diameter in the upper lobe of the left lung. The chest imaging findings suggested a benign tumor, but because of evidence of lesion enlargement and elevated serum carcinoembryonic antigen levels, we performed wide wedge resection of the left upper lobe by video-assisted thoracoscopic surgery, for diagnosis and treatment. The resected specimen was submitted for rapid pathological diagnosis during the operation, and a benign tumor, possibly sclerosing pneumocytoma, was suspected. Therefore, we completed the operation with wide wedge resection. The final histopathological diagnosis was pulmonary adenofibroma. The patient had an uneventful postoperative course, and at this writing, 6 months postoperatively, there has been no evidence of tumor recurrence. We have reported this case of pulmonary adenofibroma because the tumor is rare, has not yet been well-characterized, and has an unclear prognosis. Collection of data from a larger number of patients is necessary. (J Nippon Med Sch 2021; 88: 564-568)

**Key words:** pulmonary adenofibroma, lung tumor, video-assisted thoracoscopic surgery, immunohisto-chemistry

#### Introduction

Pulmonary adenofibroma is a rare biphasic tumor containing epithelial and stromal components. The cause and prognosis of this tumor are unclear. We report a case of pulmonary adenofibroma in which the tumor was resected by thoracoscopic surgery and the diagnosis was established by histopathology. To our knowledge, this is the first case of pulmonary adenofibroma reported in Japan.

### **Case Presentation**

A 59-year-old woman with a past medical history of pyelonephritis visited our hospital for evaluation after an abnormal opacity was found on a plain chest x-ray dur-

ing a comprehensive medical examination. She had no history of smoking. A follow-up chest x-ray showed evidence of lesion enlargement, and she was thus referred to our department for further management. The plain chest x-ray showed a subpleural nodule in the left middle lung field (Fig. 1). Chest computed tomography revealed a well-circumscribed nodule measuring 1.4 cm in diameter in the upper lobe of the left lung, and fluorodeoxyglucose positron emission tomography (FDG-PET) revealed no uptake in the lesion (Fig. 2).

Hematological and other laboratory examinations revealed no significant abnormalities, except for elevation of serum carcinoembryonic antigen (CEA) to 13.7 ng/mL. Chest imaging findings suggested a benign tumor, but

Correspondence to Takumi Sonokawa, Department of Thoracic Surgery, Nippon Medical School Hospital, 1–1–5 Sendagi, Bunkyo-ku, Tokyo 113–8603, Japan

E-mail: t-sonokawa@nms.ac.jp

https://doi.org/10.1272/jnms.JNMS.2021\_88-516 Journal Website (https://www.nms.ac.jp/sh/jnms/) because of evidence of lesion enlargement and elevation of serum CEA, we performed surgery for both diagnosis and treatment. A smooth tumor was palpable in the left upper lobe, and a wide wedge resection was performed under video-assisted thoracoscopic guidance. The resected specimen was submitted for rapid pathological diagnosis during the operation, and a benign tumor, possibly sclerosing pneumocytoma, was suspected. Therefore, we completed the operation with wide wedge resection. The operative time and estimated blood loss were 75 min and 15 mL, respectively. Histopathological examination showed a well-defined white mass (12 × 11 mm) in the left upper lobe. Cubic epithelial cells forming tubular glandular structures in a myxomatous stroma were seen (Fig. 3). Immunohistochemically, the epithelial component showed positive staining for cytokeratin (CK) 7, thyroid transcription factor 1 (TTF-1), and Napsin A, par-

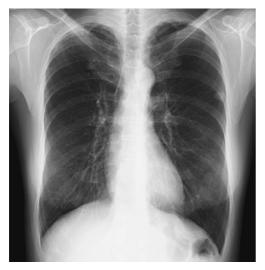

Fig. 1 Chest X-ray image showing a subpleural nodule in the left middle lung field.

tially positive staining for estrogen receptor (ER), and negative staining for progesterone receptor (PR). The surrounding stromal component showed positive staining for smooth muscle actin, cluster of differentiation (CD) 34, CD 99, bcl-2, and single transducer and activator of transcription 6 (STAT6), and partially positive staining for desmin, ER, and PR (Fig. 4). On the basis of these findings, the tumor was diagnosed as a pulmonary adenofibroma.

The patient's postoperative course was uneventful, and she was discharged on the 4th postoperative day. At this writing, 6 months postoperatively, there has been no evidence of recurrence.

## Discussion

Pulmonary adenofibroma is a rare benign tumor, in which epithelial and stromal components proliferate with formation of lobe-like structures. The cause is unknown. Adenofibroma of the lung was reported to be morphologically similar to adenofibroma of the female genital tract and fibroadenoma of the breast<sup>1,2</sup>.

Adenofibroma of the lung was first reported by Scarff and Gower<sup>1</sup>, in 1944, as "fibroadenoma of the lung". Since then, there have been about 20 case reports, but the exact number of cases is unclear because the disease nomenclature is not yet established. However, it is undoubtedly extremely rare, and to our knowledge, there have been no previous case reports of adenofibroma of the lung in Japan.

A diagnosis of pulmonary adenofibroma is usually confirmed by histopathology. It is a biphasic tumor containing epithelial and stromal components. Complex, non-necrotic glandular structures are lined by simple cubic or columnar epithelium, within a stromal component

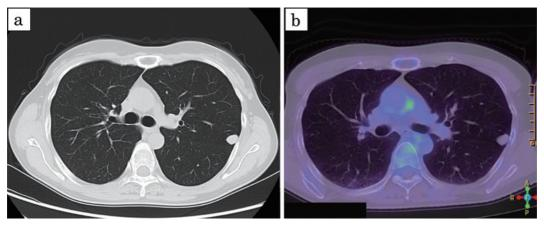

Fig. 2 Chest CT scan showing a well-circumscribed nodule in the upper lobe of the left lung (a). FDG-PET revealed no uptake in the lesion (b).

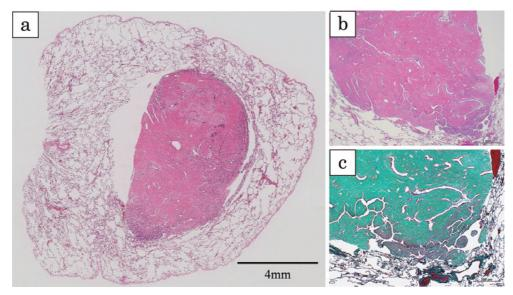

Fig. 3 Histopathological examination showed a well-defined mass measuring 12 x 11 mm (a). Cubic epithelial cells forming tubular glandular structures in a myxomatous stroma were seen (b, c).

- a) Hematoxylin-eosin stain (low-power field)
- b) Hematoxylin-eosin stain (high-power field)
- c) Elastica Masson-Goldner stain (high-power field)

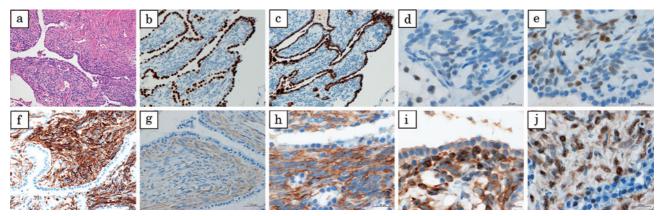

Fig. 4 Immunohistochemical findings.

Hematoxylin-eosin stain (a). The epithelial component showed positive staining for TTF-1 (b) and Napsin A (c) and partially positive staining for ER (d). The stromal component showed positive staining for CD34 (f), SMA (g), CD99 (h), bcl-2 (i) and STAT6 (j) and weak positive staining for ER (d) and PR (e).

of spindle cells. Diagnosis is based on morphologic and immunohistochemical features. We identified 14 detailed reports of cases of pulmonary adenofibroma in the English-language literature<sup>1-14</sup>. **Table 1** shows the results of immunostaining of 23 cases, including our case. Immunohistochemically, the epithelial component often shows positive staining for epithelial markers such as CK, TTF-1, epithelial membrane antigen, and Napsin A, and the stromal component often shows positive staining for mesenchymal markers, such as vimentin and CD34. According to Fusco et al.<sup>11</sup>, positive staining of the stro-

mal component for ER and PR was seen in 71% of cases (5/7), which suggests that pulmonary adenofibroma might be hormone-related. Fusco et al. also proceeded with genetic studies of the stromal components and identified a fusion gene of NAB2 exon 4-STAT6 exon 2 in 71% of cases (5/7). The authors hypothesized that pulmonary adenofibroma is a histological variant of an intrapulmonary solitary fibrous tumor. The histopathological findings and immunohistochemical findings in our case, including positive staining for STAT6, were consistent with those of previous reports.

Table 1 Literature review of immunohistochemical findings of pulmonary adenofibroma

	Authors	Year	Age	Sex	Immunohistochemical findings		
No.					Epithelial component	Stromal component	
1	Scarff RW et al.	1944	24	M	ND	ND	
2			66	M	ND	ND	
3	Suster S et al.	1993	54	F	CK, EMA	Vimentin	
4			56	M	CK, EMA	Vimentin	
5	Vitkovski T et al.	2013	29	F	CK, TTF-1	Vimentin, Desmin	
6	Wang Y et al.	2013	55	M	CK, EMA, TTF-1	Vimentin, CD34	
7	Kumar R et al.	2014	25	M	CK, EMA, TTF-1	Vimentin, CD34	
8		2014	40	F	CK7, TTF-1, Napsin A	SMA	
9		2014	55	F	CK7, TTF-1, Napsin A	SMA	
10	Braham E et al.	2014	56	M	EMA, TTF-1	Vimentin, CD34	
11	Esmaeili H et al.	2016	65	F	CK	SMA, Vimentin, CD34	
12	Hao J et al.	2016	57	F	CK7, TTF-1, Napsin A	Vimentin, Desmin, SMA, h-CALD, ER, PR, bcl-2	
13	Corzani R et al.	2017	24	M	CK, EMA, TTF-1	Vimentin	
14	Al-Amer M et al.	2017	59	M	ND	ND	
15	Fusco N et al.	2017	65	F	CK7, TTF-1, Napsin A, E-cadherin, ER	Vimentin, CD34, CD 99, bcl-2, ER, PR, STAT6	
16			67	M	CK7, TTF-1, Napsin A, E-cadherin	Vimentin, CD34, CD 99, bcl-2, STAT6	
17			75	F	CK7, TTF-1, Napsin A, E-cadherin, PR	Vimentin, CD34, CD 99, bcl-2, ER, STAT6	
18			63	F	CK7, TTF-1, Napsin A, E-cadherin	Vimentin, CD34, CD 99, bcl-2, STAT6	
19			63	M	CK7, TTF-1, Napsin A, E-cadherin	Vimentin, CD34, CD 99, bcl-2, ER, PR	
20			48	F	CK7, TTF-1, Napsin A, E-cadherin	Vimentin, CD34, CD 99, bcl-2, ER, PR	
21			74	M	CK7, TTF-1, Napsin A, E-cadherin	Vimentin, CD34, CD 99, bcl-2, STAT6	
22	Olson NJ et al.	2019	60	M	CK AE 1/3, EMA, TTF- 1, E-cadherin	CD34, ER, PR	
23	Sonokawa T et al.	2020	59	F	CK7, TTF-1, Napsin A	SMA, CD34, CD99, bcl-2, ER, STAT6	

M, Male; F, Female; ND, Not described.

Table 2 shows the clinical findings for the cases included in Table 1. The patients consisted of 12 men and 11 women (median age at diagnosis, 58 years; range, 24-75 years). Eight patients presented with some symptoms and were diagnosed as having the tumor. However, no direct relationship between the clinical symptoms and the tumors has been established. A single tumor was noted in 22 cases, and multiple tumors were observed in 1 case. Single tumors were located in the left upper lobe in 8 cases, left lower lobe in 7 cases, right upper lobe in 1 case, right middle lobe in 1 case, and right lower lobe in 4 cases; the precise tumor location was not described in 1 case (left lung). The largest tumor was 9 cm in diameter. No disease recurrence or death from the disease was observed in any patient. In the patient with multiple lesions, not all of the lesions were resected; no deterioration of residual tumors was observed, and no additional treatment was required during the observation period8. These previous reports do not provide detailed descriptions of tumor marker levels. Serum CEA level was elevated to 13.7 ng/mL in our patient, and the possibility of malignancy could not be ruled out. Although FDG-PET revealed no uptake in the present lesion, some reports have showed FDG uptake by the lesion<sup>2,9,11</sup>.

Pulmonary adenofibroma is a histopathologically benign tumor. However, its potential for malignant transformation and prognosis remain unknown. There have been reports of malignant transformation of adenofibroma in other organs, particularly in the biliary tract<sup>13</sup>. Therefore, at this time, aggressive surgical resection, such as wide wedge resection, remains the treatment of choice, as it is for other benign pulmonary tumors.

# Conclusions

We described a case of pulmonary adenofibroma requiring tumor resection by thoracoscopic surgery. This histo-

Table 2 Literature review of clinical findings of pulmonary adenofibroma

No.	Authors	Year	Age	Sex	Symptoms	Location	Size (cm)	Procedures	Outcomes
1	Scarff RW et al.	1944	24	M	None	RLL	2.5	Autopsy	_
2			66	M	None	LUL	1	Autopsy	_
3	Suster S et al.	1993	54	F	ND	RUL	1	Lobectomy	NED (8 years)
4			56	M	ND	LUL	2	Lobectomy	NED (5 years)
5	Vitkovski T et al.	2013	29	F	Chest pain	Left lung	ND	Wedge resection	NED (7 months)
6	Wang Y et al.	2013	55	M	Chest discomfort	LLL	2	Wedge resection	NED (16 months)
7	Kumar R et al.	2014	25	M	Breathlessness	LLL	4.5	Lobectomy	NED (5 years)
8		2014	40	F	Cough, hemoptysis	LLL	5	Lobectomy	NED (1 year)
9		2014	55	F	Breathlessness	LUL	2.2	Wedge resection	NED (6 months)
10	Braham E et al.	2014	56	M	Chest pain, hemoptysis	LLL	1.8	Wedge resection	NED (9 months)
11	Esmaeili H et al.	2016	65	F	Abdominal pain	LLL	9	Lobectomy	NED (1.5 years)
12	Hao J et al.	2016	57	F	ND	Multiple	0.2-1.5	Wedge resection	NED (11 months)
13	Corzani R et al.	2017	24	M	None	RLL	0.8	Wedge resection	ND
14	Al-Amer M et al.	2017	59	M	Cough, breathlessness	LUL	0.87	CT-guided biopsy	ND
15	Fusco N et al.	2017	65	F	ND	LUL	2.5	ND	NED (9 months)
16			67	M	ND	LLL	2	ND	NED (17 months)
17			75	F	ND	LUL	3	ND	NED (12 months)
18			63	F	ND	RLL	1.5	ND	NED (9 months)
19			63	M	ND	LLL	1.8	ND	NED (22 months)
20			48	F	ND	RML	1.9	ND	ND
21			74	M	ND	RLL	0.5	ND	NED (10 months)
22	Olson NJ et al.	2019	60	M	None	LUL	1.7	Wedge resection	NED (2 years)
23	Sonokawa T et al.	2020	59	F	None	LUL	1.4	Wedge resection	NED (5 months)

M, Male; F, Female; NED, No evidence of disease recurrence; LUL, Left upper lobe; LLL, Left lower lobe; RUL, Right upper lobe; RML, Right middle lobe; RLL, Right lower lobe; ND, Not described.

pathologically benign tumor is very rare, and additional data from future cases will necessary to elucidate the characteristics, cause, and prognosis of the tumor.

**Conflict of Interest:** The authors declare no competing interests.

#### References

- 1. Scarff RW, Gowar FJS. Fibroadenoma of the lung. J Pathol Bacteriol. 1944;56:257–9.
- 2. Kumar R, Desai S, Pai T, Pramesh CS, Jambhekar NA. Pulmonary adenofibroma: clinicopathological study of 3 cases of a rare benign lung lesion and review of the literature. Ann Diagn Cytopathol. 2014;18:238–43.
- Suster S, Moran CA. Pulmonary adenofibroma: report of two cases of an unusual type of hamartomatous lesion of the lung. Histopathology. 1993;23:547–51.
- Vitkovski T, Zeltsman D, Esposito M, Morgenstern N. Pulmonary adenofibroma: cytologic and clinicopathologic features of a rare benign primary lung lesion. Diagn Cytopathol. 2013;41:991–6.
- Wang Y, Xiao HL, Jia Y, et al. Pulmonary adenofibroma in a middle-aged man: report of a case. Surg Today. 2013;43: 690–3.
- Braham E, Helal I, Mlika M, Kilani T, El Mezni F. Pulmonary adenofibroma: report of a rare case with amyloid deposit. J Cytol Histol. 2014;6:295.
- Esmaeili H, Azimpouran M, Shokohi B, Mostafidi E, Karbasi M. Pulmonary adenofibroma; a rare finding. Am J Case Rep. 2016;4:100–7.

- 8. Hao J, Zhang C, Cao Q, Zou J, Wang C. Pulmonary adenofibroma: report of a case with multiple masses. Ann Clin Lab Sci. 2016;46:691–5.
- Corzani R, Bellan C, Luzzi L, et al. A rare pulmonary adenofibroma mimicking a metastatic lesion. Clin Surg. 2017;2:1961.
- 10. Al-Amer M, Abdeen Y, Shaaban H, Alderink C. Solitary pulmonary adenofibroma in a middle-aged man with bladder cancer. Lung India. 2017;34:570–2.
- Fusco N, Guerini-Rocco E, Augello C, et al. Recurrent NAB2-STAT6 gene fusions and receptor-α expression in pulmonary adenofibromas. Histopathology. 2017;70:906– 17
- Olson NJ, Czum JM, de Abreu FB, Linos K, Black CC. Synchronous pulmonary adenofibroma and solitary fibrous tumor: case report and review of the literature. 2019:27:322-7.
- 13. Akin O, Coskun M. Biliary adenofibroma with malignant transformation and pulmonary metastases: CT findings. Am J Roentgenol. 2002;179:280–1.

(Received, October 8, 2020) (Accepted, December 7, 2020)

Journal of Nippon Medical School has adopted the Creative Commons Attribution-NonCommercial-NoDerivatives 4.0 International License (https://creativecommons.org/licenses/by-nc-nd/4.0/) for this article. The Medical Association of Nippon Medical School remains the copyright holder of all articles. Anyone may download, reuse, copy, reprint, or distribute articles for non-profit purposes under this license, on condition that the authors of the articles are properly credited.