

Photogravure

Non-invasive Detection and Assessment of Coronary Artery Disease with Multidetector-row Computed Tomography

Hiromitsu Hayashi¹, Shiro Onozawa¹, Tatsuo Kumazaki¹ and Teruo Takano²

¹Department of Radiology and ²first Internal Medicine, Nippon Medical School

Fig. 1

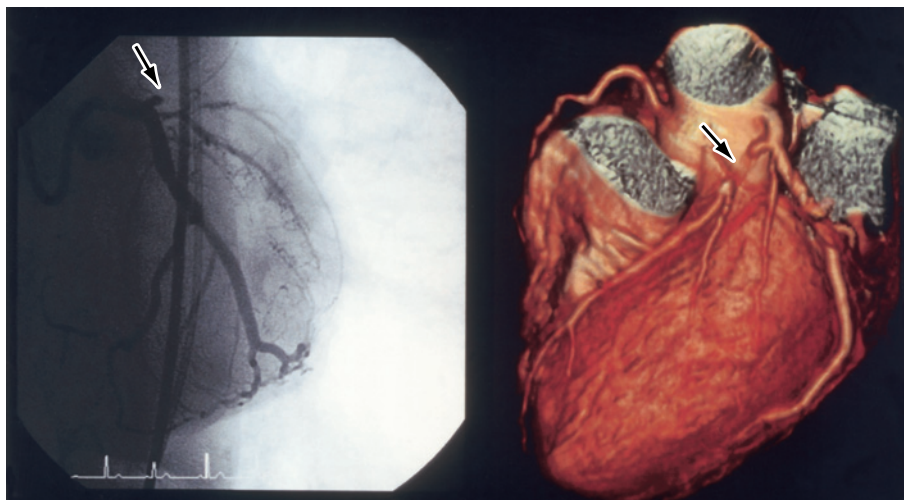

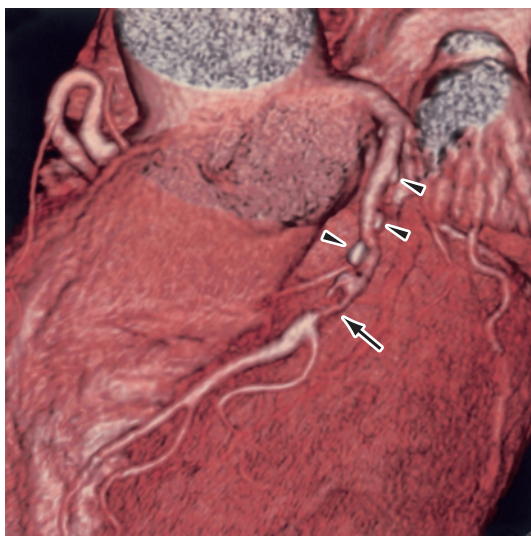

Fig. 2A

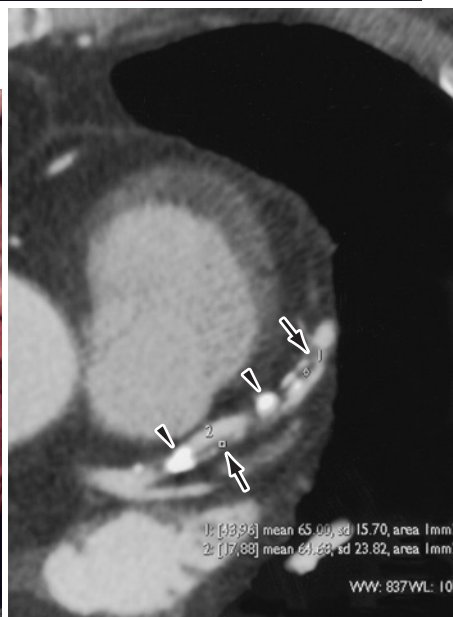

Fig. 2B

The fast volume coverage of retrospective ECG-gated multidetector-row helical CT (MDCT) allows for acquisition of the entire heart volume with nearly isotropic spatial resolution($0.5 \times 0.5 \times 0.6$ mm)within a single breath-hold. The sub-millimeter spatial resolution enables depiction of the major and also of peripheral coronary artery segments with lumen diameter down to 1 mm.

The results of studies of stenosis detection have shown that coronary CT angiography can reliably detect and exclude high-grade stenosis $> 50\%$ ¹. In addition, preliminary data indicate that MDCT angiography might allow detection and evaluation of atherosclerotic plaques in different stages. The differentiation of lipid-rich, fibrous and calcified plaques using coronary CT angiography correlates well with the intracoronary ultrasound results based on measurement of the mean HU-value in the lesion². Non-invasive follow-up after

Correspondence to Hiromitsu Hayashi, MD, Department of Radiology, Nippon Medical School, 1 1 5 Sendagi, Bunkyo-ku, Tokyo 113 8603, Japan

E-mail: hhayashi@nms.ac.jp

Journal Website (<http://www.nms.ac.jp/jnms/>)



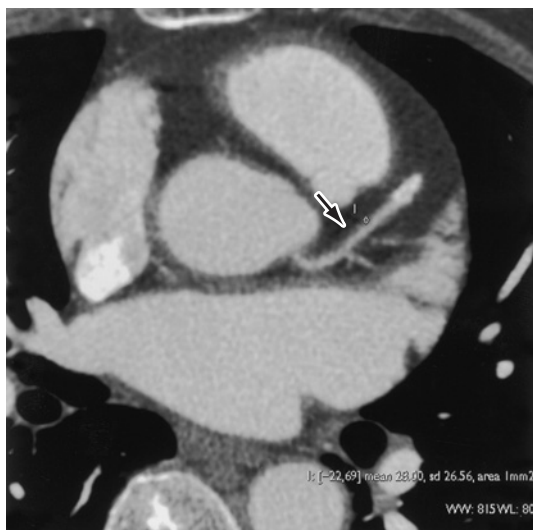

Fig. 3A



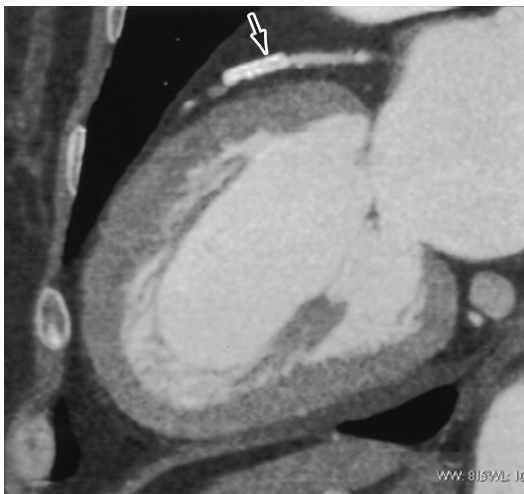

Fig. 3B

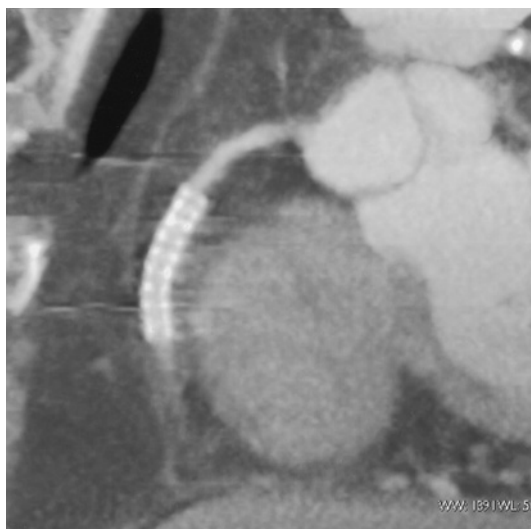

Fig. 4

percutaneous coronary intervention or coronary bypass surgery with ECG-gated coronary CT angiography can be an important tool for post-interventional patency confirmation or for early detection of restenosis.

The development of MDCT creates exciting opportunities for diagnostic imaging. In the future, MDCT might play an important part in extended plaque scoring for risk stratification for acute coronary events.

Fig. 1 Coronary angiography (left) and coronary CT angiography (right) in patient with angina pectoris. The proximal left descending artery is totally occluded (arrow). Coronary CT angiography clearly demonstrates the distal part of the left descending artery.

Fig. 2 Coronary CT angiography in patient with angina pectoris

A: The severe stenosis of the left descending artery is nicely depicted (arrow). Calcified plaques are also demonstrated (arrowheads)

B: Calcified (arrowheads) and fibrous plaques (arrows) are clearly visualized.

Fig. 3 Coronary CT angiography in patients with unstable angina after stent insertion

A: Diffuse arterial wall thickening with soft plaque (mean HU number: 28) is depicted (arrow)

B: Stent patency can be qualitatively assessed (arrow)

Fig. 4 Follow-up examination after stent insertion with coronary CT angiography

The inner-stent lumen can be visualized.

[References]

1. Ohnesorge BM, Becker CR, Flohr TG, Reiser MF: Multi-slice CT in cardiac imaging. Springer, Berlin, 2002.
2. Kopp A: Heart and coronary arteries. Multidetector Computed Tomography Technology: Advanced in Imaging Techniques (Bonomo L, Foley DW, Imhof H, Rubin GD, eds) 2003; pp 57-78, Royal Society of Medicine Press, London.